

FIG. 1
PRIOR ART:
LEFT SIDE OF HEART: SAGITTAL SECTION

Diagram illustrating the right heart, showing the epicardial surface. Key features labeled include:

- 20: Right ventricle
- 24: Right atrium
- 26: Superior vena cava
- 28: Inferior vena cava
- 30: Right ventricle (inferior border)
- 32: Right atrium (superior border)
- 34: Right ventricle (lateral border)
- 40: Right ventricle (inferior border)
- 42: Right atrium (lateral border)
- 46: Right ventricle (lateral border)
- 48: Right ventricle (inferior border)

RIGHT HEART:
EPICARDIAL SURFACE

FIG. 2B









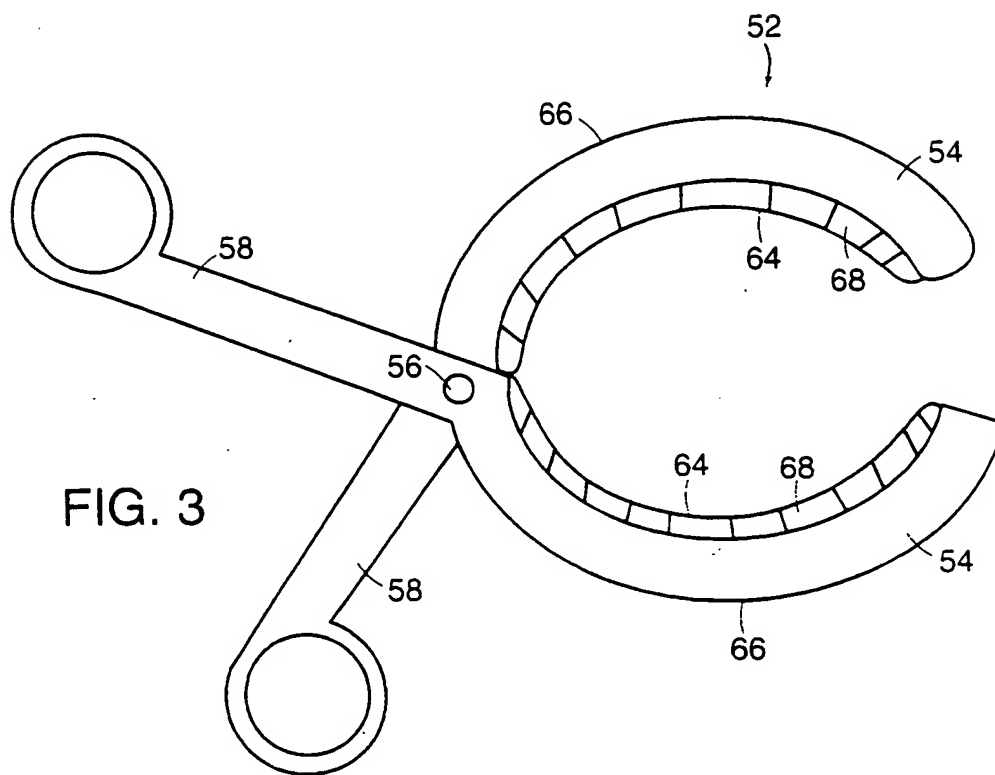

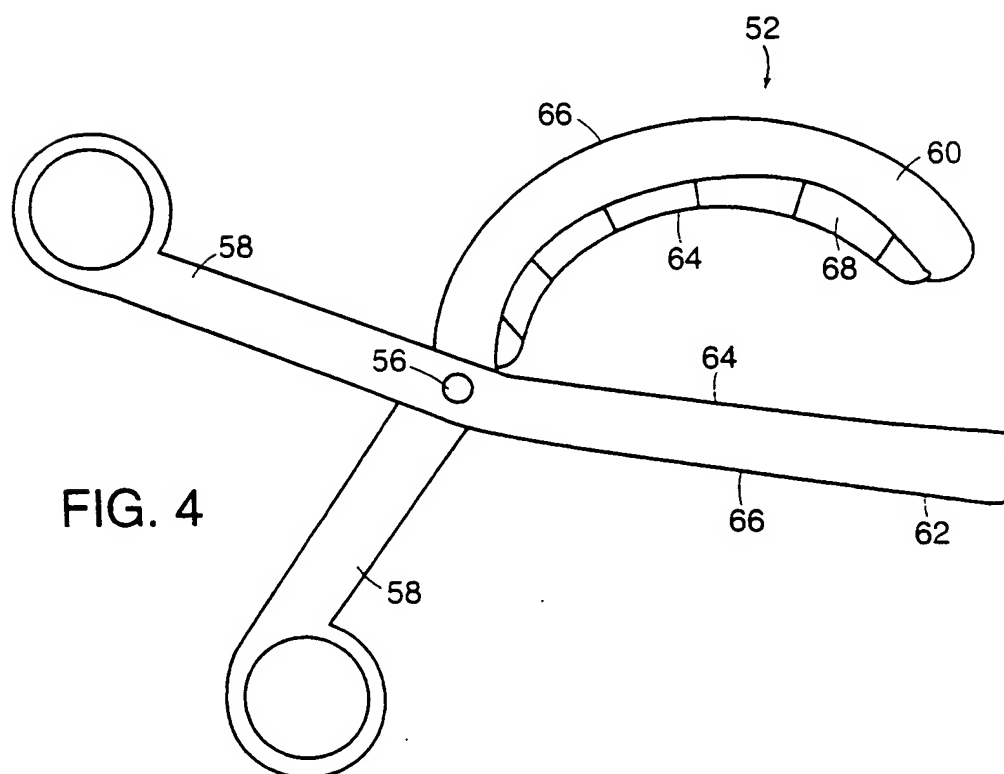

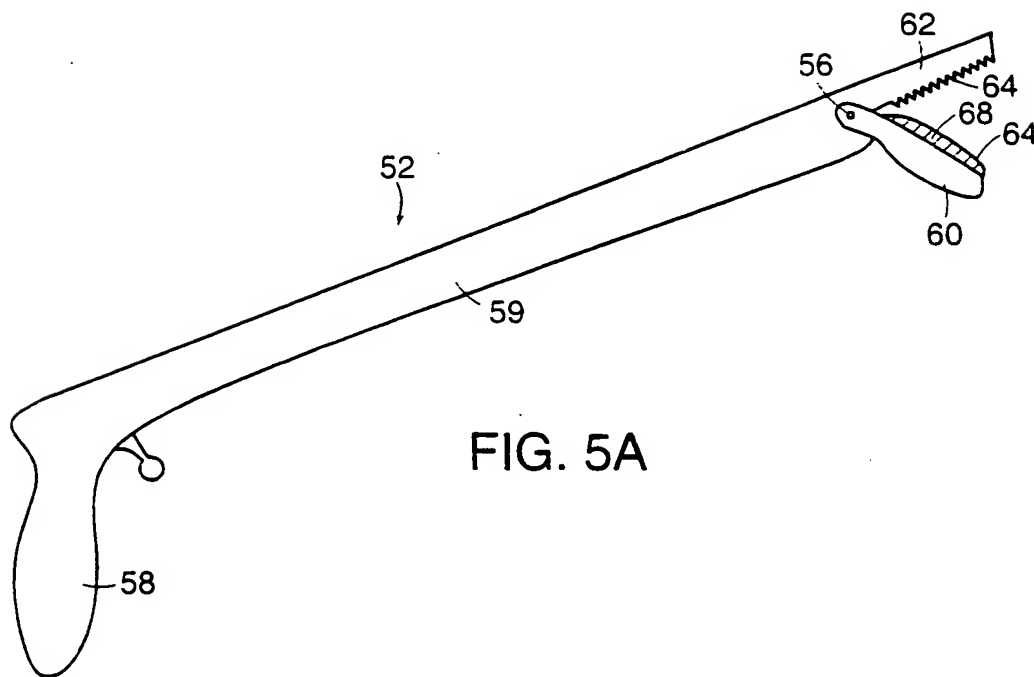

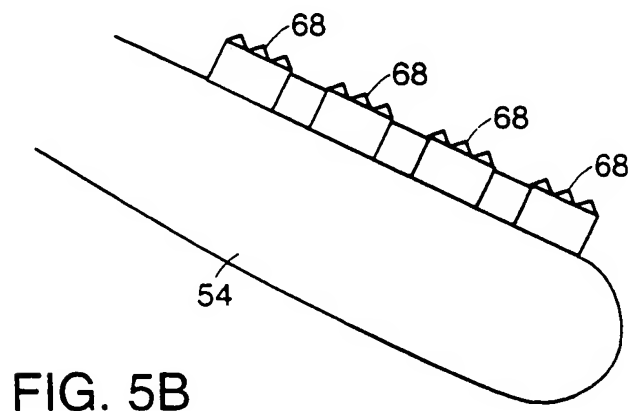

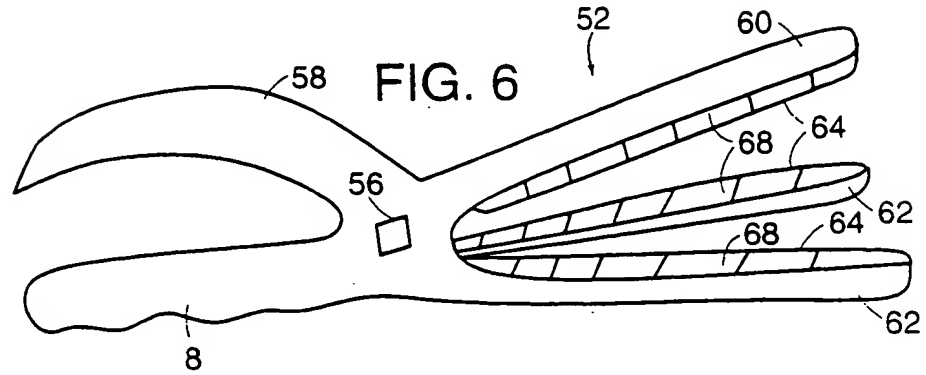

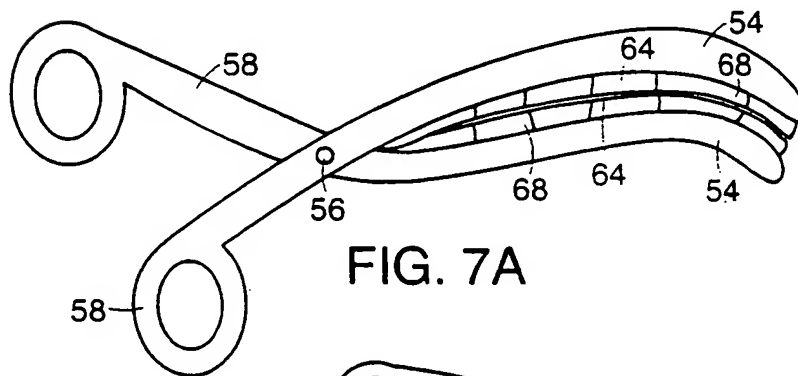

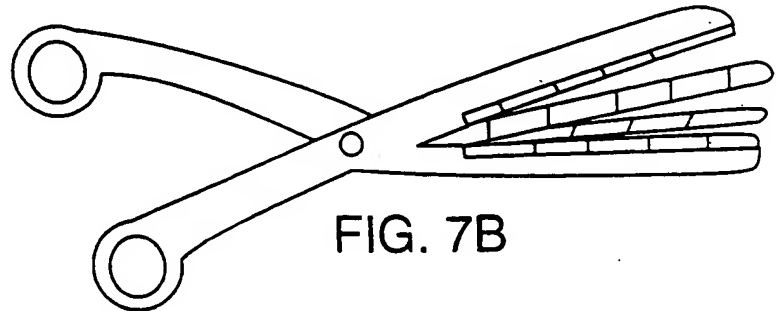

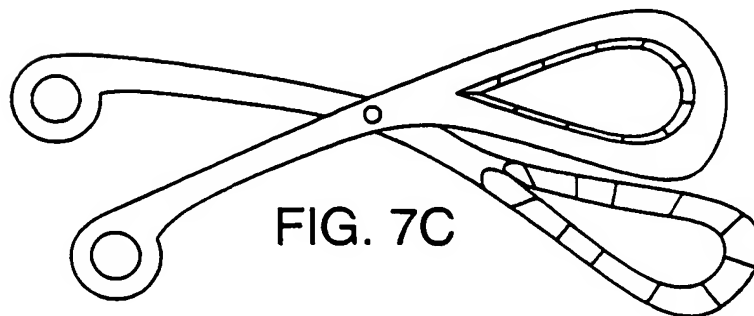

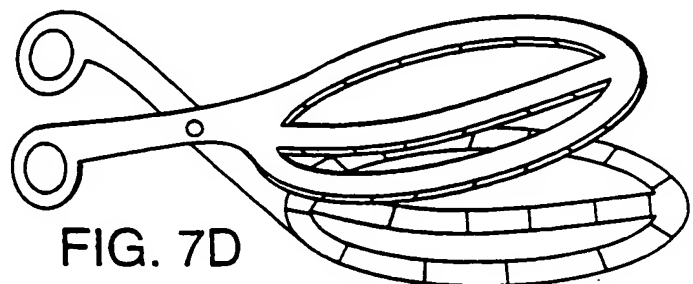

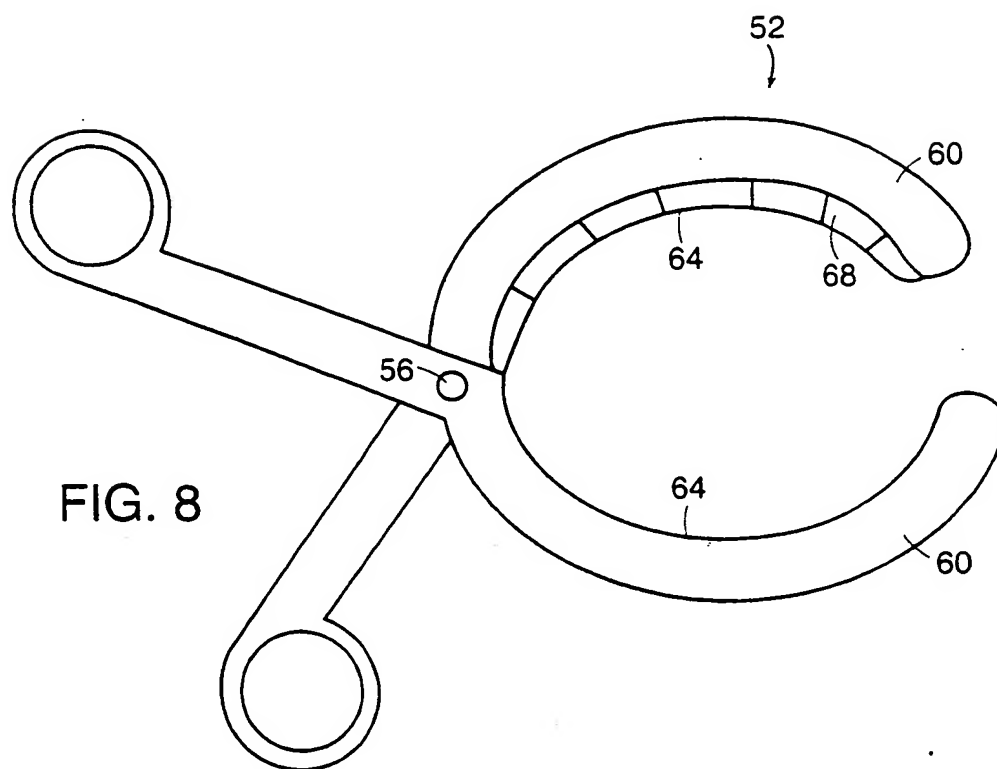

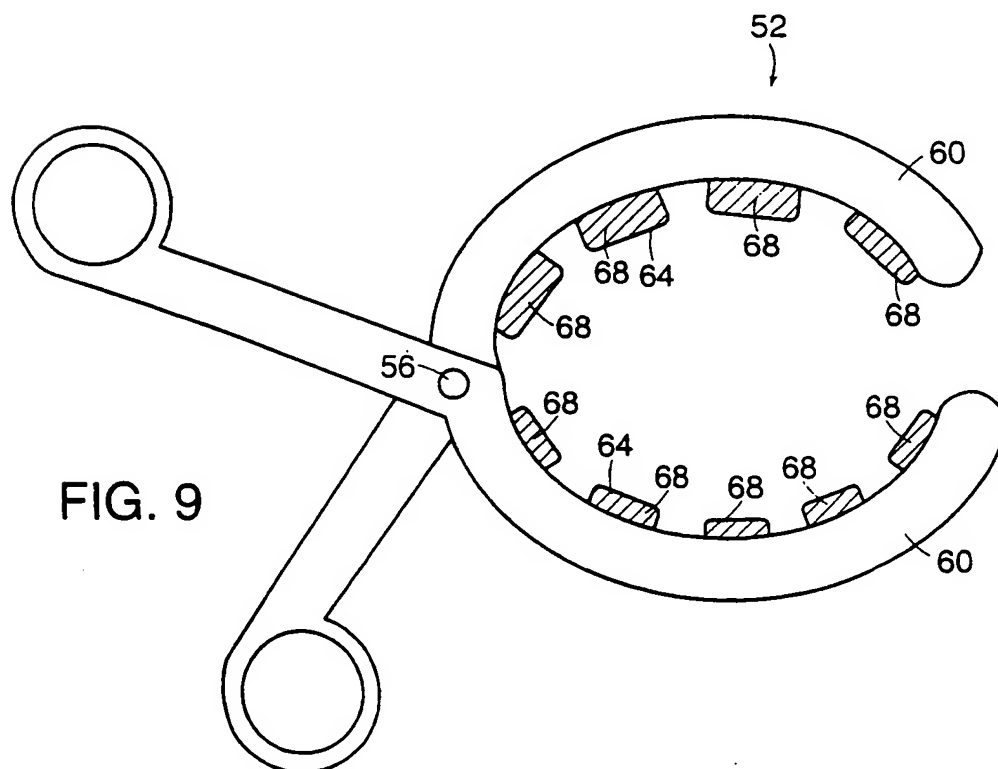

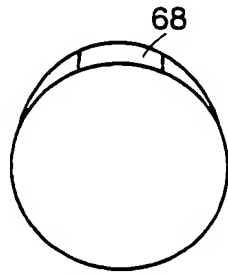

FIG. 10A

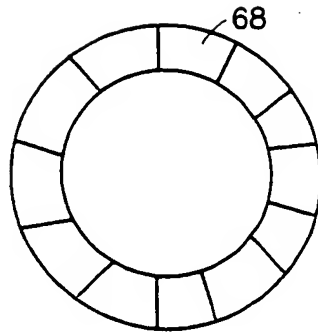

FIG. 10B

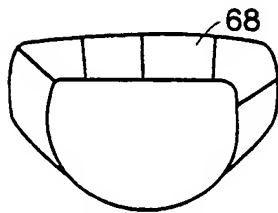

FIG. 10C

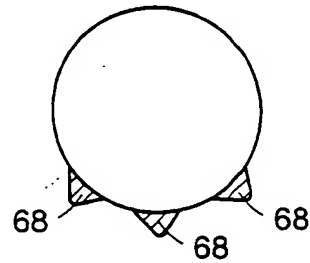

FIG. 10D

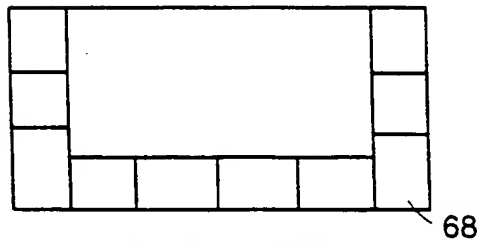

FIG. 10E

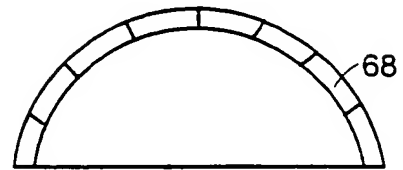

FIG. 10F

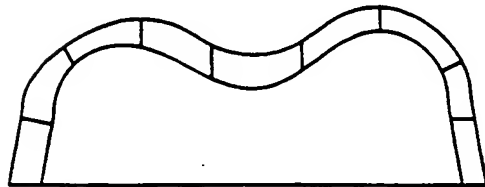

FIG. 10G

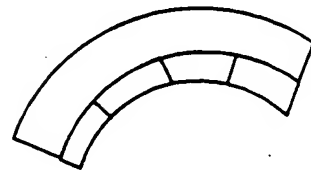

FIG. 10H

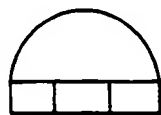

FIG. 10I



FIG. 10J



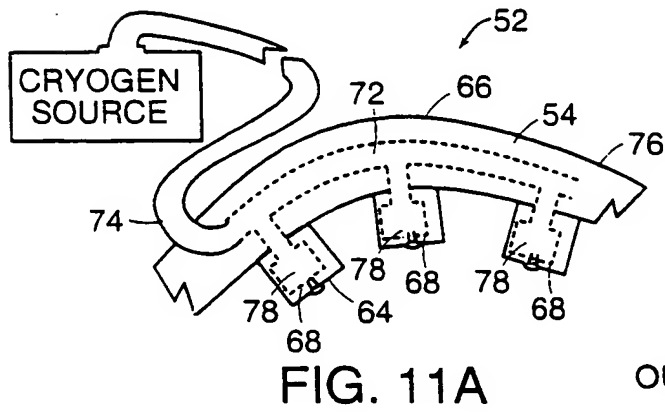

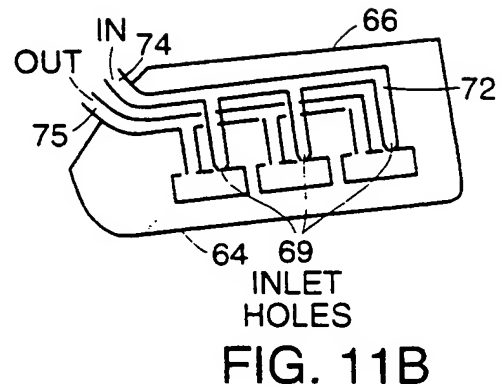

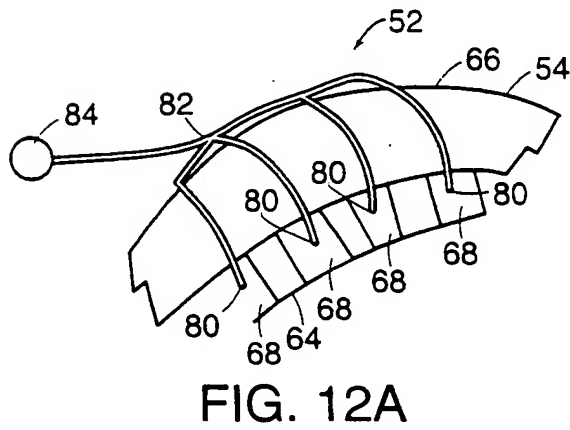

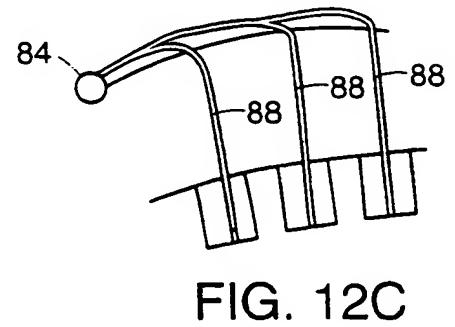

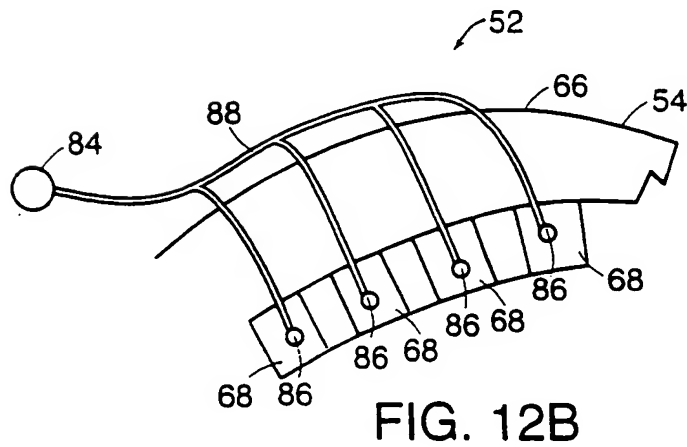

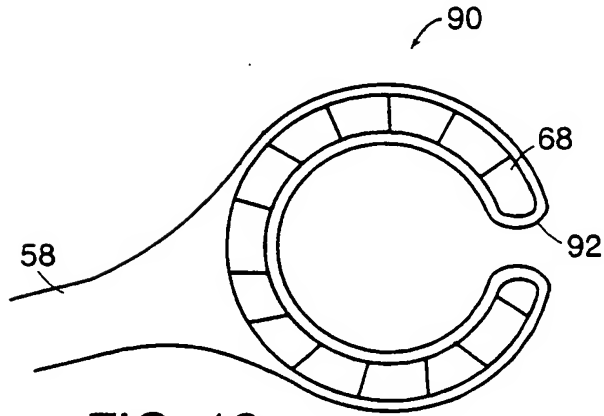

FIG. 13

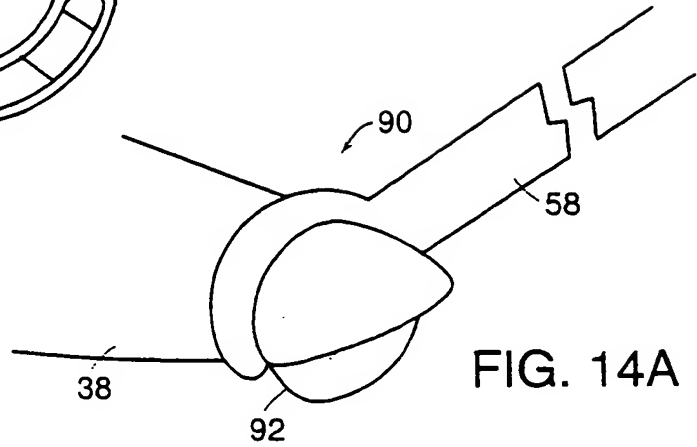

FIG. 14A

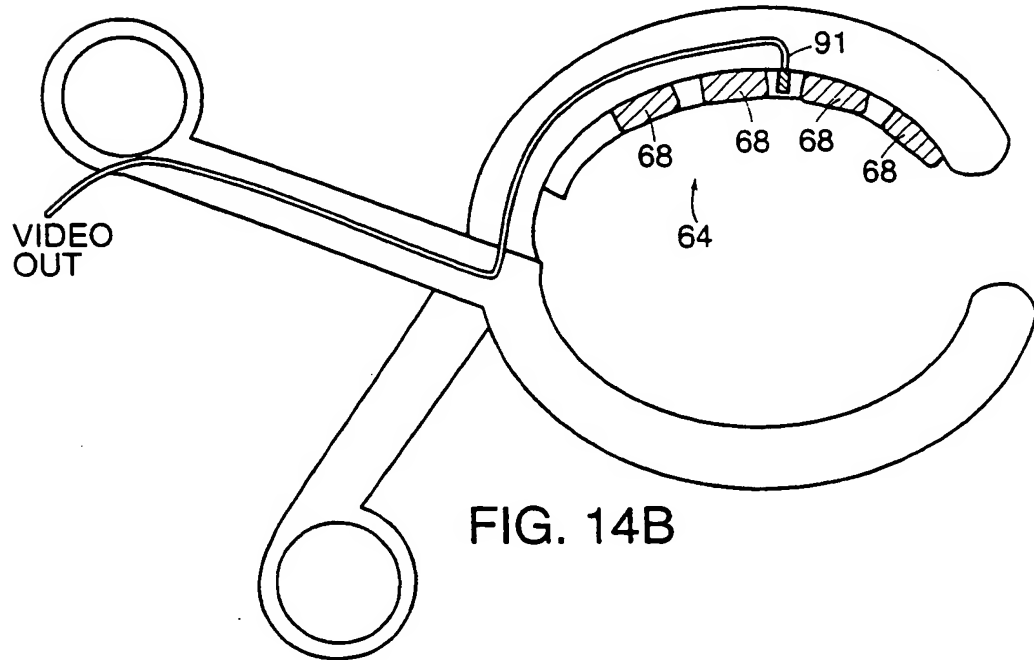

FIG. 14B

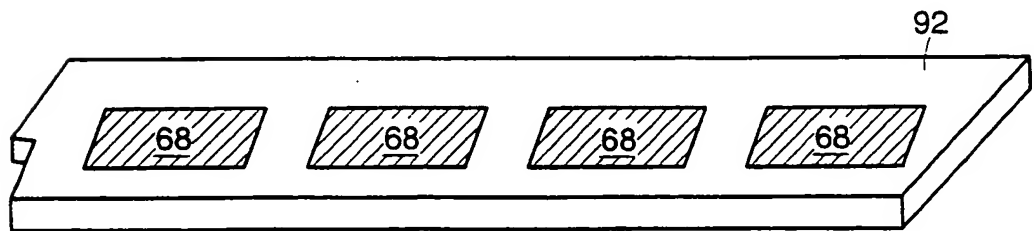

FIG. 15

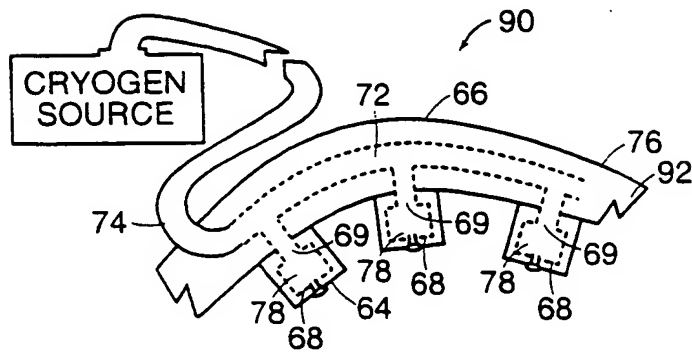

FIG. 16A

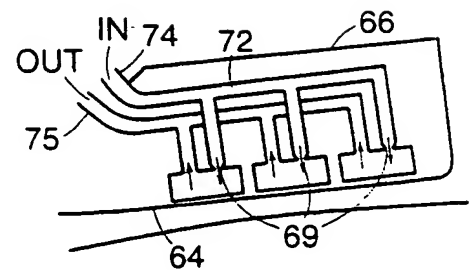

FIG. 16B

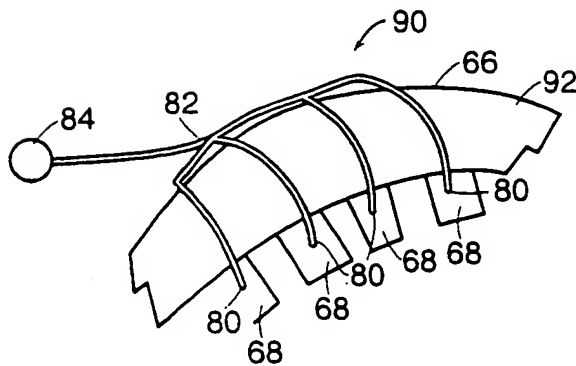

FIG. 17A

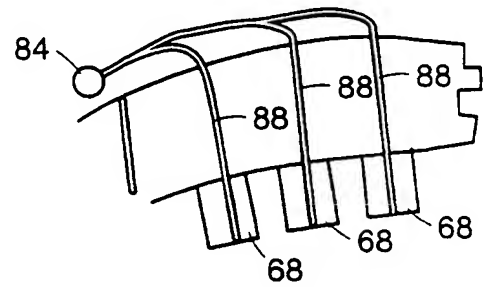

FIG. 17C

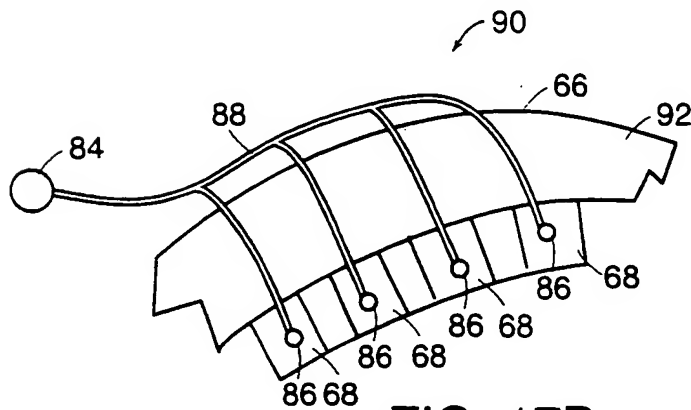

FIG. 17B



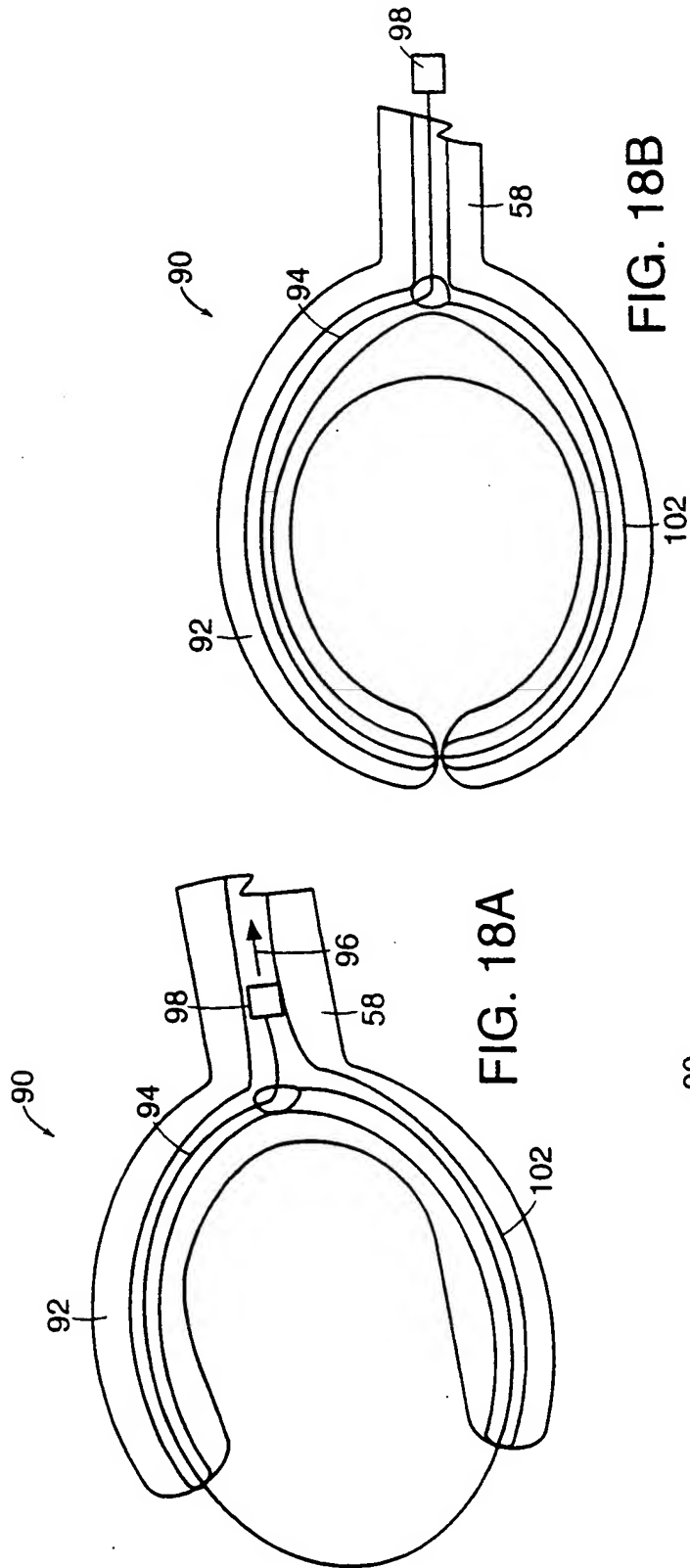

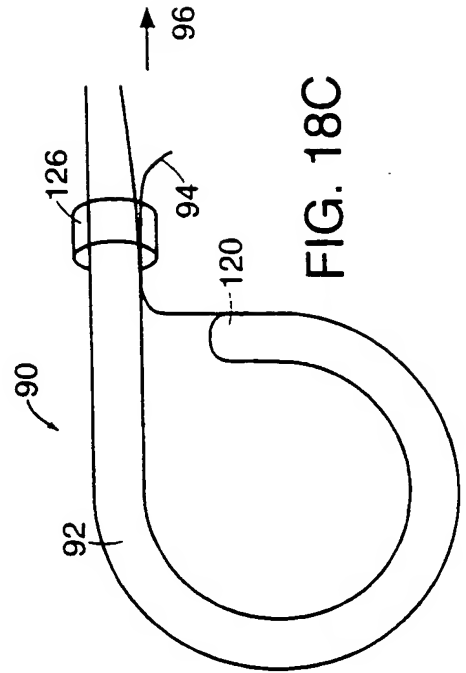

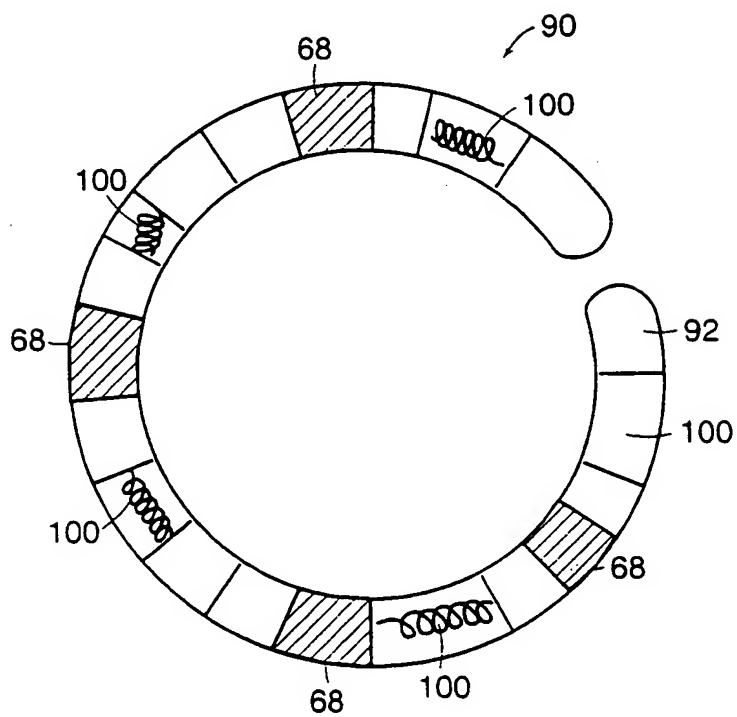

FIG. 20

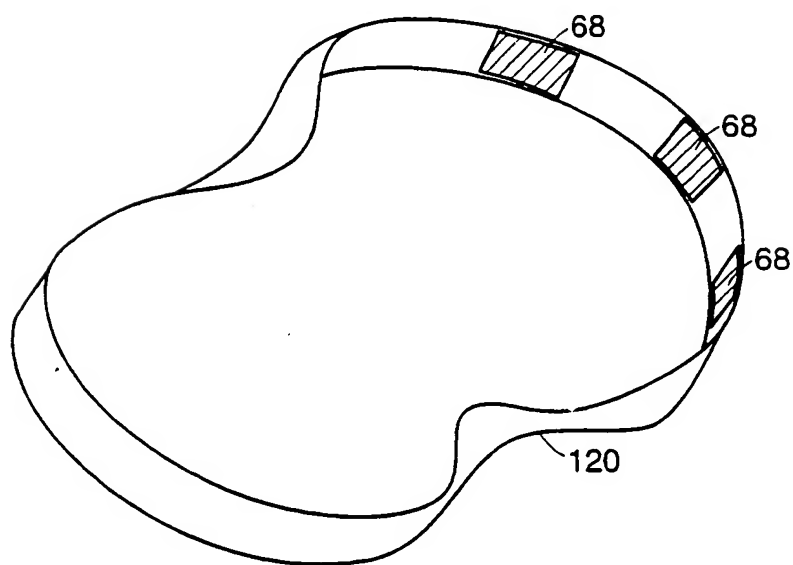

FIG. 19

